

## **Minor p190 Fusion Transcript in CML- A case report**

### **Abstract:**

Objective: Detection of minor (p190) BCR-ABL fusion protein in a CML patients.

Case Report: A 26-year-old female presented with complaints of pain abdomen and episodes of vomiting. On examination her vitals were stable and there was moderate splenomegaly. The peripheral blood and bone marrow cytological features were consistent with myeloproliferative neoplasm. Fluorescent in situ hybridization (FISH) for BCR ABL was positive, with 87% of cells showing fusion transcript. However, Real Time Polymerase chain reaction (RT-PCR) for p210 BCR-ABL was found to be negative. In view of high morphologic index of suspicion for CML, further molecular analysis was carried out for BCR/ABL fusion transcript variants along with JAK2 V617F mutations.

Conclusion: The patient was found to be positive for BCR/ABL p190 e1a2 fusion transcript, while BCR/ABL p210 fusion transcript was negative.

**Key words:** Minor (p190), BCR-ABL fusion transcript, Chronic Myeloid Leukemia, Real Time Polymerase chain reaction.

### **Introduction**

Chronic myeloid leukemia (CML) is characterized by the Philadelphia (Ph) chromosome which exists in three principal forms (P190, P210, and P230) that arise from distinct breakpoints in the BCR gene on chromosome 22, resulting in translocation of BCR exon 1, exons 1–12/13 , or exons 1–19 , respectively, to the c-ABL gene on chromosome 9 [1]. The majority of patients (>90%) with CML express a 210-kDa BCR-ABL (t (9; 22)(q34;q11) protein, while patients with Ph<sup>+</sup> ALL commonly express a 190-kDa BCR-ABL protein 9 [2]. Only a subgroup of patients with CML express 190 kDa BCR-ABL fusion protein and its presence indicates poor response to treatment [3]. We report a patient with CML expressing minor BCR ABL transcript (p190) due to its rarity and prognostic implications.

### **Case report**

A 26-year-old female presented with complaints of pain abdomen and episodes of vomitings. On examination her vitals were stable and there was moderate splenomegaly. Laboratory investigations showed leukocytosis of  $234 \times 10^9/L$ , hemoglobin (Hb) level of 10.7g/dL and platelet count of  $2.25 \times 10^9/L$ . Bone marrow evaluation showed promyelocytes (03%), myelocytes (13%), metamyelocytes (09%), eosinophils (08%), basophils (12%), blasts (06%), neutrophils (43%) and lymphocytes (03%) (Figure1). The peripheral blood and bone marrow cytological features were consistent with myeloproliferative neoplasm. Cytogenetic analysis

failed due to non availability of analyzable metaphases. Fluorescent in situ hybridization (FISH) for BCR ABL was positive, with 87% of cells showing fusion transcript (Figure 2). However, Real Time Polymerase chain reaction (RT-PCR) for p210 BCR-ABL was found to be negative. In view of high morphologic index of suspicion for CML, further molecular analysis was carried out for BCR/ABL fusion transcript variants along with JAK2 V617F mutations (GeneLab). The patient was found to be positive for BCR/ABL p190 e1a2 fusion transcript, while BCR/ABL p210 fusion transcript was negative. The Jak2V617F mutation analysis was also tested negative (Table I).

Transcript expression load for BCR-ABL p190 e1a2 (m-bcr) was found to be 63.4% by quantitative RT-PCR. She was started on Veenat 400 mg/day. On follow-up at 3 months, her copy number for the e1a2 transcript by qRT-PCR (Genelab) was found to be 15.44%. The dosage of Veenat was escalated to 600mg/day. At 6 months follow-up her e1a2 transcript load decreased to 6.5% estimated by qRT-PCR (Genelab), continued on treatment with same dosage. There was reduction in transcript load at 9 months follow-up with 3.72% of p190 e1a2 transcript levels. She was evaluated for imatinib resistance (Oncquest) and the results were positive for E255V in P-loop of ABL1 kinase domain of BCR/ABL1 transcript.

## **Discussion**

Majority of CML patients express 210-kDa BCR-ABL (t (9; 22)(q34;q11) protein and minor transcript positivity is rare. In our institute, which is a tertiary care cancer center, minor transcript constituted 1.78% (1/56) of newly diagnosed CML patients tested by Real Time PCR. This finding was in agreement with the reported frequency in literature [3-8].

In translocation of t(9;22), ABL part in the chimeric protein is constant while the BCR portion varies greatly, resulting in different sizes of the BCR sequence, hence it is not only a reflection of the site of breakage but may also be a result of alternative splicing [9]. Blast phenotype can be predicted by BCR-ABL transcript type and levels in association with pattern of secondary genetic changes. CML or B cell acute lymphoblastic leukemia can arise from p210 and p190 based on transduction of stem cells or progenitor cells, supported by in vivo studies. Higher frequency of p190 in acute lymphoblastic leukemia might be due to BCR intron 1 breaks formed by a lymphoid specific mechanism, so its rare in CML. Genomic breakpoints in p190 and p210 BCR-ABL indicate distinct mechanisms of action [10,11].

E255V in P-loop of ABL1 kinase domain of BCR/ABL1 transcript being positive in our patient, is a clinically relevant mutation and has been previously reported in patients who develop resistance to imatinib mesylate [12]. Poor prognosis of CML patients expressing minor BCR ABL transcript, with survival ranging from 3 months to 9 years was reported [13]. Treatment with imatinib, as frontline therapy, achieved complete hematological response showing no

molecular remission in our patient similar to other studies [3,5,6,14]. In contrast Radojkovic et al., reported response to imatinib treatment in a patient with Philadelphia negative, p190 BCR-ABL positive CML[15].

A higher number of patients need to be evaluated along with the monitoring of response to tyrosine kinase inhibitors with high end techniques and understand the resistance to therapy, to determine the prognostic significance.

**Conclusion:** In CML patients BCR-ABL t(9;22) translocations variants need to be tested, as these variants would help in quantitative analysis at follow up. The rare variants would aid in determining the prognostic significance, as the presence of p190 BCR ABL indicates resistance to imatinib therapy.

**Acknowledgements :** We thank Dr. Sundaram C for her help with formatting, and organization of the manuscript. Genelab for performing Jak2V617F mutational analysis

**Competing Interests :** Authors have declared that no competing interests exist

## **Ethical Approval:**

The study was approved by the institutional ethics committee (EC Reference No: IEC/2019/162).

## **Consent Disclaimer:**

As per international standard, patient's written consent has been collected and preserved by the author(s).

## **AUTHORS' CONTRIBUTIONS**

1. N.Lavanya<sup>1</sup> - Author A - designed the study, performed the statistical analysis, wrote the protocol, and wrote the first draft of the manuscript
2. Faiq Ahmed<sup>1</sup> - Author B - performed the statistical analysis, wrote the protocol, critical revision of manuscript
3. Manasi Mundada<sup>1</sup> - Author C - managed the literature searches
4. Rachna Kherl - Author D - managed the literature searches
5. Sandhya Devi G<sup>1</sup> - Author E - technical support
6. Sudha S Murthy<sup>1</sup> - Author F - supervision
7. Senthil J Rajappa<sup>2</sup> - Author G – Clinical details

1. Department of Laboratory Medicine, BIACH & RI, Hyderabad, INDIA.

2. Department of Medical Oncology, BIACH & RI, Hyderabad, INDIA

Corresponding author details including full address, e-mail address and phone number or mobile number

Dr. Lavanya. N, Senior Scientific Officer,  
Department of Laboratory Medicine,

Basavatarakam Indo American Cancer Hospital & Research Institute  
Road No 14, Banjara Hills, Hyderabad 500034, Andhra Pradesh, INDIA.  
Ph No: +91-40-23551235, Fax No:+91-40-23542120  
E-mail: [nambaru.lavanya@gmail.com](mailto:nambaru.lavanya@gmail.com)

## References:

1. Li S, Ilaria RL Jr, Million RP, Daley GQ, Van Etten RA. The P190, P210, and P230 forms of the BCR/ABL oncogene induce a similar chronic myeloid leukemia-like syndrome in mice but have different lymphoid leukemogenic activity. *J Exp Med* 1999;189:1399-412.
2. Ismail SI, Naffa RG, Yousef AM, Ghanim MT. Incidence of bcr-abl fusion transcripts in healthy individuals. *Mol Med Rep* 2014;9:1271-6.
3. Xue M, Wang Q, Huo L, Wen L, Yang X, Wu Q *et al.* Clinical characteristics and prognostic significance of chronic myeloid leukemia with rare BCR-ABL1 transcripts. *Leuk Lymphoma*. 2019 Jul 1:1-7.
4. Baccarani M, Castagnetti F, Gugliotta G, Rosti G, Soverini S, Albeer A, Pfirrmann M. The proportion of different BCR-ABL1 transcript types in chronic myeloid leukemia. An international overview. *Leukemia* 2019;33:1173-1183.
5. Gong Z, Medeiros LJ, Cortes JE, Zheng L, Khoury JD, Wang W *et al.* Clinical and prognostic significance of e1a2 BCR-ABL1 transcript subtype in chronic myeloid leukemia. *Blood Cancer J*. 2017 ;7:e583.
6. Verma D, Kantarjian HM, Jones D, Luthra R, Borthakur G, Verstovsek S, *et al.* Chronic myeloid leukemia (CML) with P190 BCR-ABL: analysis of characteristics, outcomes, and prognostic significance. *Blood* 2009;114:2232-5.
7. Yaghmaie M, Ghaffari SH, Ghavamzadeh A, Alimoghaddam K, Jahani M, Mousavi SA, *et al.* Frequency of BCR-ABL fusion transcripts in Iranian patients with chronic myeloidleukemia. *Arch Iran Med* 2008;11:247-51.

8. Goh HG, Hwang JY, Kim SH, Lee YH, Kim YL, Kim DW. Comprehensive analysis of BCR-ABL transcript types in Korean CML patients using a newly developed multiplex RT-PCR. *Transl Res* 2006 :148:249-56.
9. Deininger MW, Goldman JM, Melo JV. The molecular biology of chronic myeloid leukemia. *Blood* 2000;96:3343-56.
10. Score J, Calasanz MJ, Ottman O, Pane F, Yeh RF, Sobrinho-Simões MA, *et al.* Analysis of genomic breakpoints in p190 and p210 BCR-ABL indicate distinct mechanisms of formation. *Leukemia* 2010 :24:1742-50.
11. Li S, Ilaria RL, Jr., Million RP, Daley GQ, Van Etten RA. The P190, P210, and P230 forms of the BCR/ABL oncogene induce a similar chronic myeloid leukemia-like syndrome in mice but have different lymphoid leukemogenic activity. *J Exp Med.* 1999;189:1399–1412
12. Soverini S, Hochhaus A, Nicolini FE, Gruber F, Lange T, Saglio G *et al.* BCR-ABL kinase domain mutation analysis in chronic myeloid leukemia patients treated with tyrosine kinase inhibitors: recommendations from an expert panel on behalf of European Leukemia Net. *Blood* 2011;118:1208-15.
13. Ohsaka A, Shiina S, Kobayashi M, Kudo H, Kawaguchi R. Philadelphia chromosome-positive chronic myeloid leukemia expressing p190 (BCR-ABL). *Intern Med* 2002;41:1183-7.
14. Andrikovics H, Nahajevszky S, Szilvási A, Bors A, Adám E, Kozma A *et al.* First and second line imatinib treatment in chronic myelogenous leukemia patients expressing rare e1a2 or e19a2 BCR-ABL transcripts. *Hematol Oncol* 2007;25:143-7.
15. Radojkovic M, Ristic S, Pavlovic S, Colovic M. Molecular response to imatinib in patient with Ph negative p190 BCR-ABL transcript positive chronic myeloid leukemia with cyclic leukocytosis. *Leuk Res* 2009 :33:10-2.



Table I: Chromosomal alterations for t(9;22) in Chronic myeloid leukemia and Jak2 Mutation

No.	Chromosomal alteration	Genes involved	Fusion gene	Result
1	t(9;22)(q34;q11)		b2a2	Not detected
		MAJOR (p210)	b2a3	Not detected
		BCR(22q11) and ABL (9q34)	b3a2	Not detected
			b3a3	Not detected
2	t(9;22)(q34;q11)	MINOR (p190)	e1a2	<b>Detected</b>
		BCR(22q11) and ABL (9q34)	e1a3	Not detected
3	t(9;22)(q34;q11)	MICRO (p230)	e19a2	Not Detected
		BCR(22q11) and ABL (9q34)		
	Jak2		V617F	Not Detected

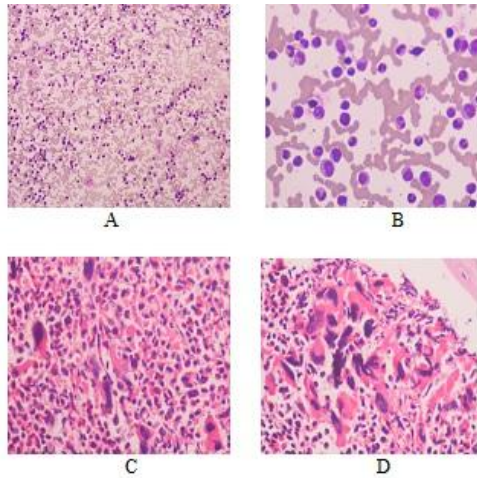

Fig 1 : A - Peripheral smear showing overwhelming leukocytosis (Leishman 4X)  
B - Peripheral smear showing shift to left and basophilia (Leishman 40X)  
C - Bone marrow biopsy: Myeloid hyperplasia(H&E stain 40X)  
D - Bone marrow biopsy: Focal clustering of megakaryocytes(H&E 40X)

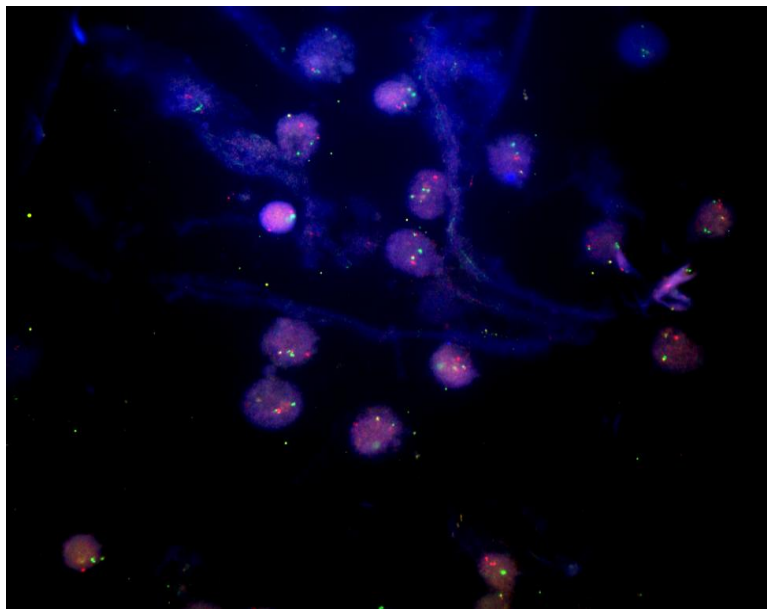

Figure 2 : ZytoLight ® SPEC BCR/ABL1 Dual Color Dual Fusion Probes were used for detection of BCR-ABL 1 rearrangements. Bone marrow biopsy tissue section with translocation affecting the BCR/ABL1 loci as indicated by one separate orange signal, one separate green signal and two orange/green fusion signals.