

# **Sunitinib Use for Metastatic Renal cell Carcinoma Associated with Necrotizing Cavitory Pulmonary Aspergillosis with *Aspergillus flavus*: Case Report and Review of Literature**

**Suganthini Krishnan Natesan,<sup>1,2</sup>**

John D. Dingell VA Medical Center <sup>1</sup> and Wayne State University Detroit <sup>2</sup>,  
MI, USA.

## **Correspondence:**

Suganthini Krishnan Natesan MD FIDSA  
Chief, Division of Infectious Diseases  
John D. Dingell VA Medical Center  
Associate Professor of Medicine  
Wayne State University  
Detroit, MI USA  
[Suganthini.krishnannatesan@va.gov](mailto:Suganthini.krishnannatesan@va.gov)  
ao2700@wayne.edu

**Keywords**

*Aspergillus flavus*, pulmonary aspergillosis, Sunitinib, small molecule tyrosine kinase inhibitors, ibrutinib, metastatic renal cell carcinoma, immunocompromised

## Abstract

Sunitinib associated chronic necrotizing cavitary pulmonary aspergillosis has rarely been reported in literature. This article describes a patient with biopsy proven papillary renal cell carcinoma initially treated by radical nephrectomy. He presented about 8 months later with progressively worsening abdominal pain, headache, weight loss of 40 pounds and investigation revealed extensive retroperitoneal and mediastinal lymphadenopathy with brain metastasis. He was evaluated by oncology and started on cycles of sunitinib with dexamethasone, which he took for about 6+ months. He presented to the hospital in respiratory distress requiring intubation and ICU admission and CT scan of thorax revealed a new large consolidation with necrosis and a cavity. Given suspicion of opportunistic fungal infection with sunitinib, he was started on empiric Vancomycin, Zosyn and Voriconazole. He underwent bronchoscopy, bronchoalveolar lavage and cultures revealed *Aspergillus flavus*. Subsequently serum and BAL (bronchoalveolar lavage) galactomannan were reported positive as well. Given poor prognosis, patient's family elected for comfort measures.

## Introduction

Historically, the major risk factors for opportunistic invasive fungal infections (IFI) include hematopoietic stem cell or solid organ transplant, prolonged neutropenia, graft versus host disease requiring immune suppression, chronic steroid therapy and cancer chemotherapy. Most of these risk factors increase the risk for IFI by direct and indirect effects on T cell and B cell function. The last decade has witnessed the approval of various highly sophisticated specific immune signal pathway inhibitors that has resulted in an unprecedented clinical success rates for treatment of cancer and other autoimmune diseases. Sunitinib is one such agent that belongs to a class of small molecule tyrosine kinase inhibitors (TKIs), others being imatinib, ibrutinib, tofacitinib and ponatinib). It is an indolin-2 analog with a broad spectrum of action and inhibits multiple receptor kinases. Currently, it is indicated as primary therapy for patients with metastatic renal cell carcinoma and imatinib-resistant stromal tumors [1, 2]. Fungal and mycobacterial opportunistic infections have been reported from patients on TKIs [3, 4]. Pulmonary aspergillosis following treatment with sunitinib has been rarely reported. To our knowledge only two cases have been reported so far in literature [5, 6]. This article reports a case of necrotizing cavitary pulmonary aspergillosis in a patient who was on treatment with sunitinib for metastatic papillary renal cell carcinoma.

## Case Report

A 69-year old male with past medical history of paroxysmal atrial fibrillation, hypertension and COPD (Chronic obstructive pulmonary disease) initially presented in 5/2014 with diffuse abdominal pain, weight loss of 40 pounds and hematuria. Was evaluated by urology team, MRI (Magnetic Resonance Imaging) revealed a large left renal mass. He underwent biopsy of the mass, pathology revealed papillary renal cell carcinoma and he underwent left radical nephrectomy in October 2016. It was a 12x11x8 cm mass involving upper, middle and lower poles of the left kidney extending into the perinephric tissue and renal pelvis. Resection margins and lymph nodes were negative for carcinoma. A follow-up screening CT scan (Computerized Tomographic Scan) of thorax, abdomen and pelvis showed no evidence of metastasis except for a 1.5 cm pre-carinal lymph node. Hence there was no need for adjuvant chemotherapy and he was followed in outpatient clinic. He was admitted again in June 2017 for abdominal pain, weight loss again, new onset tremors and partial seizures associated with abnormal gait. He was evaluated by neurology team, CT brain at that time showed a new 2.6 X 1.7 X 2.4 cm right parietal lobe brain mass and CT thorax and abdomen showed extensive paraaortic and retroperitoneal lymphadenopathy consistent with metastasis. He was seen by oncology team and started on sunitinib in June 2017 and was to follow with neurosurgery team for brain biopsy. However, he lost to follow up and was brought to emergency room in August 2018 with progressively

worsening shortness of breath, dry cough with significant weight loss on sunitinib. He went into respiratory failure requiring intubation and admission to the intensive care unit. His chest X-ray and CT thorax showed a new large consolidation in right upper lobe with necrosis and cavitation with some necrotic areas noted in middle and lower lobes as well (Figures 1 and 2). CT scan of brain was unchanged from 8 months ago with the same 2cm mass. He was started on empiric Vancomycin and Piperacillin-tazobactam intravenously.

Given that he had been on sunitinib monthly with dexamethasone, and suspicion for Aspergillosis, he was also started on voriconazole intravenously. He also underwent bronchoscopy and bronchoalveolar lavage (BAL). Bacterial cultures, AFB (Acid fast bacilli) stain/PCR (polymerase chain reaction)/culture, and pneumocystis DFA(Direct fluorescence antibody) test/cytology stain were all negative. Fungal cultures reported *Aspergillus flavus*, subsequently serum and BAL galactomannan tests were reported positive. Family declined a brain biopsy and patient's condition continued to decline. Given critical clinical status with extensive metastasis and overall poor prognosis, family elected for comfort measures and patient expired. Autopsy was discussed but declined by family.

## **Discussion**

Unlike acute invasive pulmonary aspergillosis, chronic necrotizing pulmonary aspergillosis is a distinct clinical entity reported in patients with chronic lung disease such as COPD, pulmonary fibrosis, bronchiectasis etc. especially patients on long term steroid therapy. Introduction of the novel small molecule Bruton tyrosine kinase inhibitors (TKIs, eg: ibrutinib) and multi-receptor tyrosine kinase inhibitors (RTKI, eg: sunitinib) has revolutionized the management of certain cancers including mantle cell lymphoma, chronic lymphocytic leukemia, Waldenstrom's macroglobulinemia, diffuse large B-cell lymphoma, primary central nervous system lymphoma, metastatic refractory renal cell carcinoma and imatinib-resistant stromal cancers, with durable response rates [3, 4]. Prolongation of survival with these agents comes with the cost of increased risk of bacterial and fungal infections. Among the TKIs, ibrutinib, tofacitinib, and dasatinib carry a black box warning for opportunistic infections including pneumocystis, aspergillosis, and reactivation of tuberculosis, varicella-zoster and cytomegalovirus infections [7-16]. Sunitinib specifically targets members of the split-kinase domain family of receptor tyrosine kinases (RTKs) including the vascular endothelial growth factor receptors type 1 and 2 (VEGFR 1,2), platelet-derived growth factor receptors (PDGFR  $\alpha,\beta$ ), fibroblast growth factor receptor (FGFR1), FMS-related tyrosine kinase (FLT3), stem cell factor receptor (c-KIT), rearranged during transfection (RET) kinase and colony-stimulating factor 1 receptor, resulting in

direct and indirect B and T cell dysfunction at various levels [1, 2]. Despite such severe immune dysregulation/suppression, sunitinib related opportunistic infections is very rare. To our knowledge, only two cases of sunitinib related chronic necrotizing aspergillosis have been reported in literature.

## **Conclusion**

Although the use of TKIs has exponentially increased in the recent years, IFIs are only rarely reported in these patients. Most of these patients also received high dose dexamethasone monthly with sunitinib therapy. Prednisone at doses of  $\geq 10$ mg per day is known to be a major risk factor for Invasive aspergillosis. Our patient received oral dexamethasone for one day every month during chemotherapy. This in general is not known to be associated with IFIs. However, the risk for IFIs cannot be attributed to TKIs alone. It is likely that the risk for IFIs is multifactorial including genetic predisposition, concomitant steroid use, pre-existing chronic pulmonary disease and the specific immune target inhibited. It is essential for clinicians to have an insight into the mechanism of action of TKIs, immune pathways inhibited and the immunopathogenesis that would further help delineate the risk for specific bacterial, viral or fungal opportunistic infections. Enhanced clinical surveillance and implementation of prophylactic strategies based on risk stratification would aid in the prevention, early diagnosis and management of these infections.



**Ethical Approval:**

As per international standard , written ethical approval has been collected and preserved by the author(s).

**Consent Disclaimer:**

As per international standard or university standard, patient's consent has been collected and preserved by the authors.

**References**

1. Chow LQM, Eckhardt SG. Sunitinib: from rationale design to clinical efficacy, *J Clin Oncol*. 2007;25:884-894.
2. Faivre S, Dimitri G, Sargent W, Raymond E. Molecular basis for sunitinib efficacy and future clinical development, *Nat Rev Drug Discov*. 2007; 6:734-745.
3. Zarakas MA, Desai JV, Chamilos G, Lionakis MS. Fungal Infections with Ibrutinib and Other Small-Molecule Kinase Inhibitors. *Curr Fungal Infect Rep*. 2019;13(3):86-98.
4. G, Lionakis MS, Kontoyiannis DP. Call for Action: Invasive Fungal Infections Associated With Ibrutinib and Other Small Molecule Kinase Inhibitors Targeting Immune Signaling Pathways. *Clin Infect Dis*. 2018;66(1):140-148.

5. E.E. Visvardis, F. Gao, M.N. Paes, O. Duprez, J. Waxman QJM. Lung Aspergillosis in renal cell carcinoma patient treated with sunitinib. *An International Journal of Medicine*. 2012;105(7):689–692.
6. Kim YW, Lee HW, Cho J, Choi HS, Lee J, Park SS, Heo EY, Jin KN, Kim DK. Conversion of aspergilloma to chronic necrotizing pulmonary aspergillosis following treatment with sunitinib: A case report. *Oncol Lett*. 2016;12(5):3472-3474.
7. Ball S, Vutthikraivit W, Maiti A, Short NJ. Infection with ibrutinib in patients with chronic lymphocytic leukemia: How strong is the association? *Eur J Haematol*. 2018;101(3):418-420.
8. Gaye E, Le Bot A, Talarmin JP, Le Calloch R, Belaz S, Dupont M, Tattevin P. Cerebral aspergillosis: An emerging opportunistic infection in patients receiving ibrutinib for chronic lymphocytic leukemia? *Med Mal Infect*. 2018;48(4):294-297.
9. Ghez D, Calleja A, Protin C, Baron M, Ledoux MP, Damaj G, Dupont M, Dreyfus B, Ferrant E, Herbauts C, Laribi K, Le Calloch R, Malphettes M, Paul F, Souchet L, Truchan-Graczyk M, Delavigne K, Dartigeas C, Ysebaert L; French Innovative Leukemia Organization (FILO) CLL group. Early-onset invasive aspergillosis and other fungal infections in patients treated with ibrutinib. *Blood*. 2018;131(17):1955-1959.

10. Baron M, Zini JM, Challan Belval T, Vignon M, Denis B, Alanio A, Malphettes M. Fungal infections in patients treated with ibrutinib: two unusual cases of invasive aspergillosis and cryptococcal meningoencephalitis. *Leuk Lymphoma*. 2017;58(12):2981-2982.
11. Peri AM, Bisi L, Cappelletti A, Colella E, Verga L, Borella C, Foresti S, Migliorino GM, Gori A, Bandera A. Invasive aspergillosis with pulmonary and central nervous system involvement during ibrutinib therapy for relapsed chronic lymphocytic leukaemia: case report. *Clin Microbiol Infect*. 2018;24(7):785-786.
12. Stankowicz M, Banaszynski M, Crawford R. Cryptococcal infections in two patients receiving ibrutinib therapy for chronic lymphocytic leukemia. *J Oncol Pharm Pract*. 2019;25(3):710-714.
13. Chan TS, Au-Yeung R, Chim CS, Wong SC, Kwong YL. Disseminated fusarium infection after ibrutinib therapy in chronic lymphocytic leukaemia. *Ann Hematol*. 2017;96(5):871-872.
14. Lafon-Desmurs B, Monsel G, Leblond V, Papo M, Caumes E, Fekkar A, Jaureguiberry S. Sequential disseminated aspergillosis and pulmonary tuberculosis in a patient treated by idelalisib for chronic lymphocytic leukemia. *Med Mal Infect*. 2017;47(4):293-296.

15. Grossi O, Pineau S, Sadot-Lebouvier S, Hay B, Delaunay J, Mialhe AF, Bretonnière C, Jeddi F, Lavergne RA, Le Pape P. Disseminated mucormycosis due to *Lichtheimia corymbifera* during ibrutinib treatment for relapsed chronic lymphocytic leukaemia: a case report. *Clin Microbiol Infect.* 2019;25(2):261-263.
16. Pouvaret A, Guery R, Montillet M, Molina TJ, Duréault A, Bougnoux ME, Galliot R, Lanternier F, Delarue R, Lortholary O. Concurrent cerebral aspergillosis and abdominal mucormycosis during ibrutinib therapy for chronic lymphocytic leukaemia. *Clin Microbiol Infect.* 2019;25(6):771-773.

**Figure 1: Chest X-ray showing large Right upper lobe consolidation with necrosis and cavitation.**



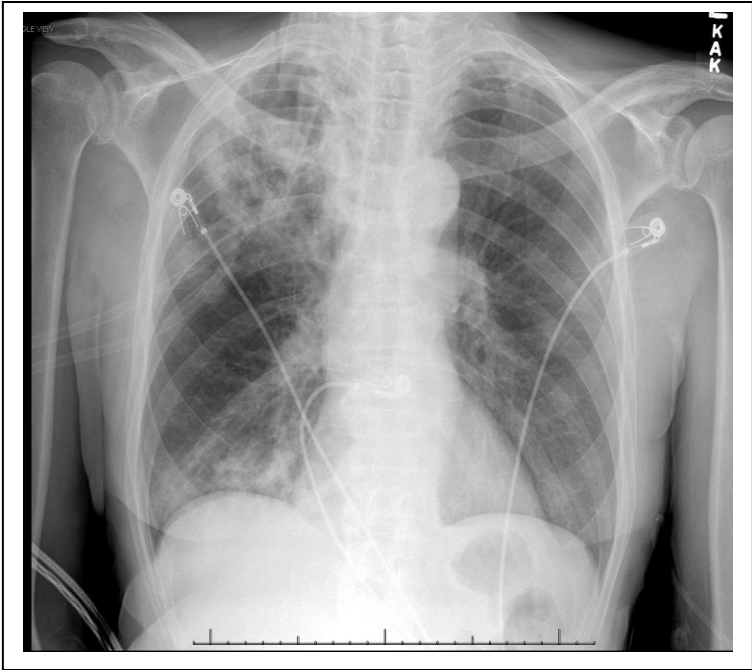

**Figure 2: CT Thorax showing the Large right upper lobe necrotizing cavitory pneumonia.**

